Asta occipital



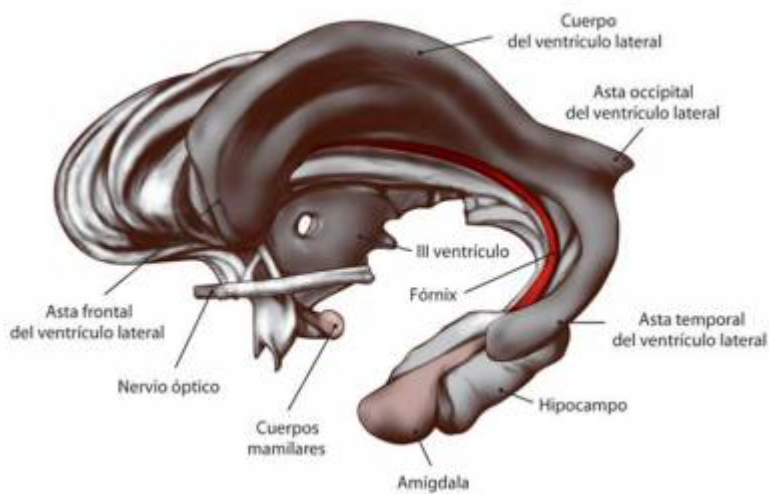

Asta ventricular, que se extiende hacia el [lóbulo occipital](#).

From:

<http://neurocirugiacontemporanea.com/> - **Neurocirugía Contemporánea ISSN 1988-2661**

Permanent link:

http://neurocirugiacontemporanea.com/doku.php?id=asta_occipital

Last update: **2019/09/26 22:24**

