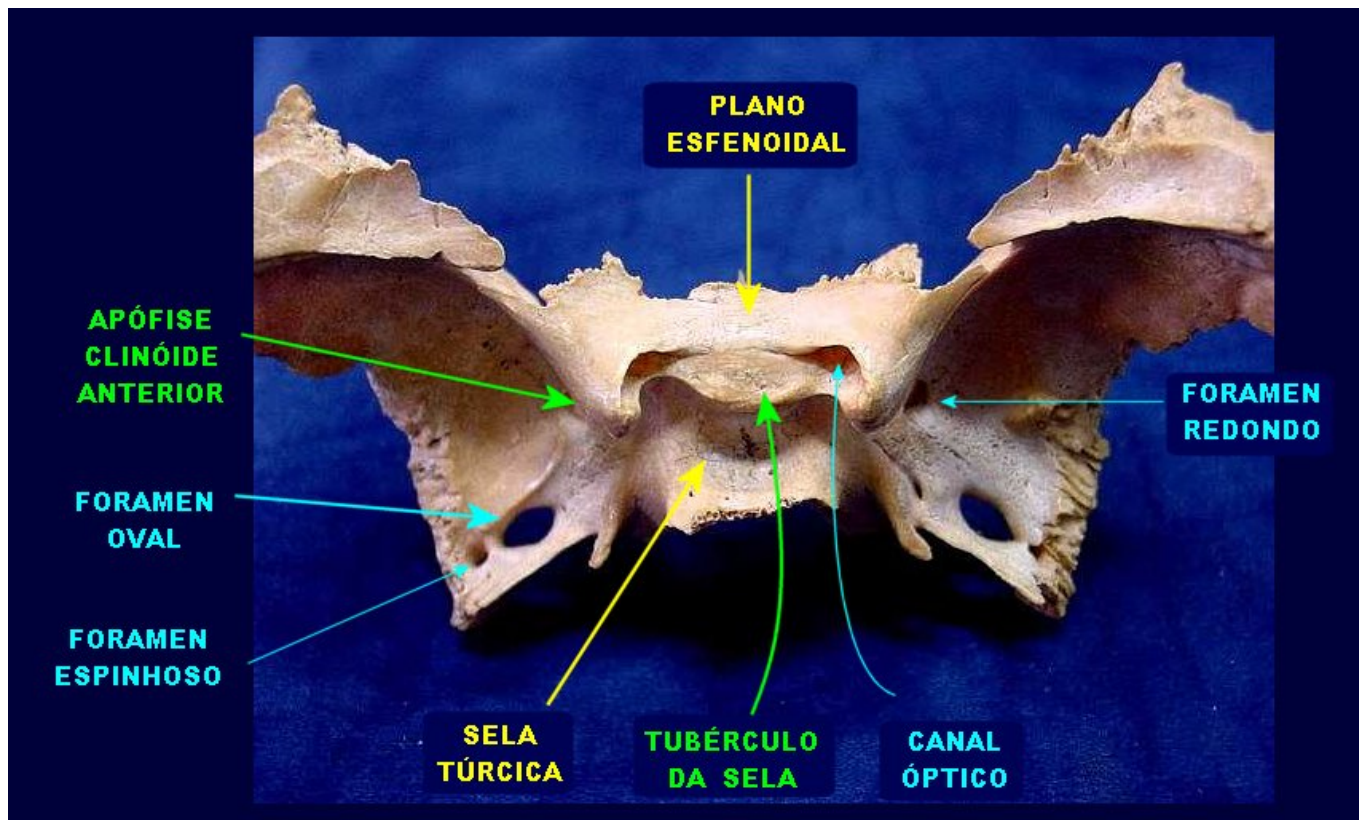




http://www.google.es/imgres?imgurl=http://anatpat.unicamp.br/Dsc85749%2B%2B.jpg&imgrefurl=http://anatpat.unicamp.br/bineuesfenoide.html&h=514&w=854&sz=93&tbnid=anVFXhRt_ITEEM:&tbnh=61&tbnw=102&zoom=1&usg=__cYvVuP6wfMWtUdnFBKa5DX85vMQ=&hl=es&sa=X&ei=3n1DULPBFeqP0AXR34HABQ&ved=0CEUQ9QEwBg&dur=408

From:

<http://www.neurocirugiacontemporanea.com/> - **Neurocirugía Contemporánea**
ISSN 1988-2661

Permanent link:

http://www.neurocirugiacontemporanea.com/doku.php?id=plano_esfenoidal

Last update: **2019/09/26 22:25**

